Classification of Breast Lesions using Gabor Wavelet Filter for Three Classes

Shre ya Sharma

Jaypee Univ. of Information Technology, Solan, Himachal Pradesh, INDIA Email ID: shreyaksharma19921@gmail.com

using three class classification.

Shruti Jain

Sahil Bhusri

Jalandhar, INDIA

Assistant Professor, Lovely Professional University Dept of Electronics & Comm. Engg., Jaypee Univ. of Information Email ID: sahilbhusri1@gmail.com Technology, Solan, Himachal Pradesh, INDIA Email ID: jain.shruti15@gmail.com

Abstract - Breast cancer is one such disease that has got great attention in the last decades. In breast cancer the breast lesion are differentiated into two classes, Benign and Malignant. In this paper Computer- Aided Detection (CAD) system is designed for detecting lesions that may indicate the presence of breast cancer. The ROI is extracted from the ultrasonic images using imageJ software and then the different image processing techniques are applied i.e. preprocessing, feature extraction, and feature classification using MATLAB. The aim of this paper is to achieve higher accuracy and results using Gabor Wavelet as compared to the previous researches done. SVM classifier is extensively used for classification. In this paper we obtained the accuracy of 89.5 %

Keywords- Breast cancer, primary Benign, primary malignant, secondary malignant, Classification, Ultrasound.

I. **INTRODUCTION**

Breast Cancer is biocide form of the cancer after the lung cancer in women, it is the most comprehensive form of cancer resulting in the loss of life. The American Cancer Society's estimated breast cancer in the United States for 2016, about 246,665 new cases of protruding breast cancer will be diagnosed in women, about 61,000 new cases of carcinoma in situ (CIS) will be diagnosed (CIS is non-intrusive and is the earliest form of breast cancer)[1]. Early detection of the cancer not only help in the proper diagnosis but also minimizes the risk of the death. Various early detection techniques are available these days including breast exam by physician, X-Ray, Ultrasonography, Magnetic Resonance Imagining (MRI) and Biopsy[2]. In a biopsy the cells or tissue are removed from the apprehensive area of the breast and are tested under a microscope to see if cancer is present. To reduce unnecessary biopsies, the most frequent method includes Mammography, Ultrasonography. X-ray mammograms may lead to early analysis of breast cancers when they are most amenable. It may also find ductal carcinoma in situ (DCIS)[3], abnormal cells in the lining of a breast duct that may develop into intrusive cancer, it is the only breast cancer screening tool known to reduce deaths from the disease[4].Ultrasound imaging, is portable and less expensive, and acts as an alternative to mammography, also being non-radioactive, non-intrusive, real time display it has low cost and better penetration ability as compared to the X-ray Mammography. Benign tumors have

well defined curve with bulbous and smooth shape and margin where as the intrusive type of cancer, malignant type tumors are having the architectural distortions, angular margins, irregular shape, acoustic shadowing, duct extension [5].

Primary Benign case is Fibroadenoma and Primary Malignant case is Carcinoma [1]. The secondary case of Malignancy is Metastasis. Till now, most of work is done to distinguish between only the Benign and Malignant class but in this work, we will distinguish between Fibroadenoma, Carcinoma, Metastasis. In this paper a computer aided design (CAD) system has been proposed for three class classification using Gabor wavelet and SVM classifier.

II. METHODOLOGY

The experimental flow of the system follows a sequence as shown in Figure 1.

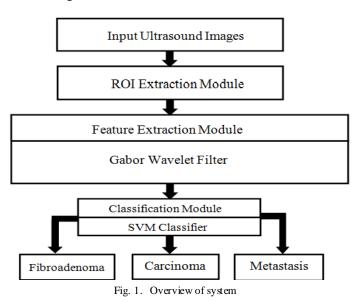

A). Database Ultrasound Images

The ultrasound images are taken for analysis of Fibroadenoma, Carcinoma, Metastasis .Data was taken for 167 cases

Copy Right © INDIACom-2017; ISSN 0973-7529; ISBN 978-93-80544-24-3

discarding the cases of biopsy and cases having blood vessels. The data base contains 60 cases of Fibroadenoma and 50 cases of Carcinoma and 57 cases of Metastasis.

B). ROI (Region of Interest) Extraction Module

The deformity in the ultrasound is identified and segmented with the help of *ImageJ* software [7]. This software helps marking and segmenting the infected area. The segmented region is confined into a rectangular box adjoining the boundaries of abnormality as shown in Fig 2 shows the three types of breast cancer while Fig 3 shows the extracted ROI.

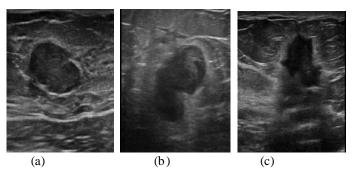

Fig. 2. (a) image of Fibroadenoma, (b) image of Carcinoma, (c) image of Met ast asis



Fig. 3. (a) ROI marked of Fibroadenoma, (b) ROI marked of Carcinoma, (c) ROI marked of Metastasis

C). Feature extraction Module

The feature extraction is the process used to transform the visually extractable and non-extractable features into mathematical descriptors [8-15]. Any pathological or traumatic discontinuity of tissue or loss of function of a part is called a lesion; this module contains texture statistical features that are classified as:

- a. Signal Processing Based Methods
- b. Statistical Methods
- c. Transform Domain Methods

In our work the transform domain over various scales by using different multi resolution schemes like wavelet packet transform (WPT) and Gabor Wavelet transform (GWT) [16-19]. It is logical to compute texture features in the transform domain as human visual system processes images in a multi scale way and scale is considered to be an important aspect for analysis of texture

Two Dimensional Gabor Wavelet Transform

The application of 2D-GWT results in a set of frequency and orientation selective filters which capture energy at specific frequency and orientation [19-22]. The 2D-GWT, considering three scale (0,1 and 2) and seven angels(22.5^{0} , 45^{0} , 67.5^{0} , 90^{0} , 112.5^{0} , 135^{0} , 157.5^{0}) resulting in a group of 21 wavelets (7×3). Mean and standard deviation are computed as features forming a texture feature vector (TFV) of length 42.

D). Classification Module

The basis for classification is, differentiation the testing samples into classes. Classification is characterized into two categories namely supervised and unsupervised classification. Under supervised classification the classes are already defined and under unsupervised classification the classes are not defined. In this paper we have used SVM classifier, which comes under the category of supervised classification.LibSVM

has been used to carry out work with SVM classifier.[12-18].The working of SVM is on the concept of decision planes in which the decision boundaries are defined. Nonlinear mapping of training in kernel based classifiers, input space to high dimensional feature space data is done using the kernel functions. The choice of the regularization parameter C and kernel parameter γ is used for having a good generalization performance. By doing the search, that is carried out in the parameter space for the values of C $\in \{24, 23..., 215\}, \gamma \in \{2.12, 2..., 24\}$, the values for C and γ are obtained. [23-27]

III. RESULTS AND DISCUSSIONS

This paper proposes a CAD system for the radiologists as a second opinion tool for the breast cancer using Gabor Wavelet transform. For classification we have different classifiers, but the most extensively used classifier is SVM. The experiments carried out in the present work signify that the Gabor Wavelet transform with 100 training set images and 67 testing set images which yields the maximum OCA of 89.5% for differential diagnosis between benign and malignant breast lesions using the ultrasound images with sensitivity of 95.45% for fibroadinoma, 88.57% for carcinoma and 80% for metastasis. The computed results are shown in the table 1.

Till yet no work has been done for three class classification. Further author didn't find any paper on Gabor wavelet for three class classification.

IV. CONCLUSION AND FUTURE WORK

After carrying out extensive literature survey, it was concluded that various CAD system designs have proven useful to the radiologists in routine medical practice as second opinion took for breast lesions classification of ultrasounds in cases where a clear discrimination cannot be made subjectively. In light of this fact, different CAD system designs employing the transform domain features. Classification of Breast Lesions based on Gabor Wavelet for Three Class Classification. As we got the result as 98% for the above work using SVM classifier.

REFERENCES

- [1] http://www.webmd.com/
- [2] http://infonews-update.blogspot.in
- [3] http://www.healthline.com/
- [4] http://www.nationalbreastcancer.org
- [5] http://www.ultrasoundcases.info/
- [6] Y.-L. HUANG, D.-R. CHEN, Y.-R. JIANG, S.-J. KUO, H.-K. WU and W. K. MOON; "Computer-aided diagnosis using morphological features for classifying breast lesions on ultrasound", Published online 31 March 2008 in Wiley InterScience (www.interscience.wiley.com). DOI: 10.1002/uog.5205; Ultrasound Obstet Gynecov; 32: 565–572, 2008.
- [7] Image Processing and Analysis in JAVA ,Image J 1.49 vesion 1.6.024
- [8] Jae-Hyun Park, Morten Grønbech Rasch, Jing Qiu, Ida Katrine Lund and Mikala Egeblad; "Presence of Insulin-Like Growth Factor Binding Proteins Correlates With Tumor-Promoting Effects of Matrix Metalloproteinase 9 in Breast Cancer, Cold Spring Harbor Laboratory, Cold Spring Harbor, NY, USA; The Finsen Laboratory, Rigshospitalet, Copenhagen N, Denmark; University of California, San Francisco, San Francisco, CA, USA; Volume 17. 421–433 421. Number 5 May 2015
- [9] S. Kaisar Alam, Ernest J. Feleppa, Mark Rondeau, Andrew Kalisz and Brian S. Garra "Ultrasonic Multi-Feature Analysis Procedure for Computer-Aided Diagnosis of Solid Breast Lesions", ULTRASONIC IMAGING 33, 17-38 (2011).
- [10] Reza Zahiri Azar, Corina Leung, Thomas Kuiran Chen, Kris Dickie, John Dixon, Kwun-Keat Chan, Laurent Pelissier "An Automated Breast Ultrasound System for Elastography";10.1109/ULTSYM.2012.0001.
- [11] Tao Tan, Bram Platel, Henkjan Huisman, Clara I. Sánchez, Roel Mus, and Nico Karssemeijer, Member, IEEE, "Computer-Aided Lesion Diagnosis in Automated 3-D Breast Ultrasound Using Coronal Spiculation"; IEEE TRANSACTIONS ON MEDICAL IMAGING, VOL. 31, NO. 5, MAY 2012
- [12] Sahil Bhusri, Shruti Jain, Jitendra Virmani, "Classification of Breast Lesions based on Laws'Feature Extraction Techniques", March 16th 18th, 2016, pp 2523-2527, 10th INDIACom: 3rd 2016 International Conference on Computing for Sustainable Global Development, BVICAM, New Delhi.
- [13] Shailja Rana, Shruti Jain, Jitendra Virmani, "Classification of Kidney Lesions using Gabor Wavelet Texture Features", March 16^{th-} 18th, 2016, pp 2528-2532, 10th INDIACom: 3rd 2016 International Conference on Computing for Sustainable Global Development, BVICAM, New Delhi.
- [14] Sahil Bhusri , Shruti Jain, Jitendra Virmani, "Breast Lesions Classification using the Amalagation of morphological and texture features" International Journal of Pharma and BioSciences (IJPBS), 7(2) B, 617-624, Apr-Jun 2016.
- [15] Shailja Rana , Shruti Jain, Jitendra Virmani, "SVM-Based Characterization of Focal Kidney Lesions from B-Mode Ultrasound

Table 1: Result of SVM classifier											
		Π.	C D	1.00		- (

		CM					0.01
	$\mathrm{TFV}(l)$		FA	CR	MS	sensitivity	OCA
Γ	TFV(42)	FA	21	0	1	95.45%	
		CR	4	31	0	88.57%	89.5%
		MS	0	2	8	80%	

TFV: Texture Feature Vector, CM: Confusion Matrix OCA:

Overall classification Accuracy, FA: Fibroadinoma, CR:

- Images ",Research Journal of Pharmaceutical, Biological and Chemical Sciences (RJPBCS),7(4), 837-846: July- Aug, 2016.
- [16] Sahil Bhusri, Shruti Jain, Jitendra Virmani, "Classification of breast lesions using the difference of statistical features" Research Journal of Pharmaceutical, Biological and Chemical Sciences (RJPBCS) ,7 (4), 1365-1372: July- Aug 2016
- [17] Shailja Rana, Shruti Jain, Jitendra Virmani "Classification of Focal Kidney lesions using Wavelet-Based Texture Descriptors", International Journal of Pharma and Bio Sciences, 7(3) B, 646-652, July-Sep 2016.
- [18] Shao-Yu Chen I, Hemg-Hua Changl, Shuo-Hui Hung3, Woei C. Chul, "Breast Tumor Identification in Ultrasound Images Using the Normalized Cuts with Partial Grouping Constraints" International Conference on BioMedical Engineering and Informatics, 2008.
- [19] Oliver Faust, U. Rajendra Acharya, and Toshiyo Tamura, "Formal Design Methods for Reliable Computer-Aided Diagnosis: A Review" IEEE REVIEWS IN BIOMEDICAL ENGINEERING, VOL. 5, 2012.
- [20] Chung-Ming Lo, Rong-Tai Chen, Yeun-Chung Chang, Ya-Wen Yang, Ming-Jen Hung, Chiun-Sheng Huang, and Ruey-Feng Chang, Senior Member, IEEE, "Multi-dimensional Tumor Detection in Automated Whole Breast Ultrasound using Topographic Watershed" DOI 10.1109/TMI.2014.2315206, IEEE Transactions on Medical Imaging TMI-2014-0170 Copyright 2010 IEEE.
- [21] Chuyang Ye1, Vivek Vaidya2, and Fei Zhao3, "Improved Mass Detection in 3D Automated Breast Ultrasound Using Region Based Features and Multi-view Information";2014.
- [22] X. Liu, Z. Huo, J. Zhang, Automated segmentation of breast lesions in ultrasound images, in: Proceedings of IEEE Engineering in Medicine and Biology Society, EMBS 2005, 2006, pp.7433–7435.
- [23] K. Drukker, M. L. Giger, and E. B. Mendelson, "Computerized analysis of shadowing on breast ultrasound for improved lesion detection," Medical physics, vol. 30, no. 7, pp. 1833–1842, 2003
- [24] S. K. Alam, E. J. Feleppa, M. Rondeau, A. Kalisz, and B. S. Garra, "Ultrasonic multi-feature analysis procedure for computer-aided diagnosis of solid breast lesions," Ultrasonic imaging, vol. 33, no. 1, pp. 17–38, 2011.
- [25] Y. L. Huang, D. R. Chen, Y. K. Liu, Breast cancer diagnosis using image retrieval for different ultrasonic systems ,in: Proceedings of IEEE ICIP,2004,pp.2957–2960
- [26] Domingues, A. V. Alvarenga, J. S. Cardoso and W. C. A. Pereira "SVM Classification of Breast Tumors on Ultrasound Images Using Morphological Features", XXIII CBEB 2012
- [27] Ali Abbasian Ardakani, MSc, Akbar Gharbali, PhD, Afshin Mohammadi, MD "Classification of Breast Tumors Using Sonographic Texture Analysis

Copy Right © INDIACom-2017; ISSN 0973-7529; ISBN 978-93-80544-24-3

Carcinoma, MS: Metastasis, l:length of TFV